IDCases 10 (2017) 22-25

Contents lists available at ScienceDirect

IDCases

journal homepage: www.elsevier.com/locate/idcases

Case study

Infective endocarditis caused by *Pseudomonas stutzeri* in a patient with Marfan syndrome: Case report and brief literature review

Ahmad Shalabi^a, Tristan Ehrlich^a, Hans-Joachim Schäfers^a, Sören L. Becker^{b,*}

^a Department of Thoracic and Cardiovascular Surgery, Saarland University, Homburg/Saar, Germany

^b Institute of Medical Microbiology and Hygiene, Saarland University, Homburg/Saar, Germany

ARTICLE INFO

Keywords: Pseudomonas stutzeri Diagnosis Infection Endocarditis Mediterranean Basin

ABSTRACT

Invasive infections due to *Pseudomonas stutzeri* have rarely been described and mainly occur in immunocompromised individuals. We report a case of infective endocarditis caused by *P. stutzeri* after previous cardiac surgery in a Lebanese patient with Marfan syndrome. We review the literature and conclude that this pathogen may be of particular medical relevance in the Mediterranean Basin.

Introduction

Human infections due to non-fermentative bacteria of the genus *Pseudomonas* account for considerable morbidity and mortality worldwide. While most infections are caused by *P. aeruginosa*, other *Pseudomonas* spp. may also give rise to severe infections, albeit less frequently. *P. stutzeri* has been reported as a pathogen that may occasionally cause severe deep-seated infections such as vertebral osteomyelitis and meningitis in immunocompromised individuals [1].

Here, we describe a case of infective endocarditis caused by *P. stutzeri* in a Lebanese patient with Marfan syndrome, and we review the literature to elucidate specific factors related to severe *P. stutzeri* infections.

Case report

A 22-year-old male patient with Marfan syndrome was referred to our hospital in Germany for severe and symptomatic aortic insufficiency. He had undergone valve-preserving aortic root replacement (valve reimplantation) and concomitant mitral repair with implantation of an annuloplasty ring three years earlier in his home country, Lebanon. After having lived in Germany for two years, he had developed severe and symptomatic aortic insufficiency. Echocardiography on admission showed severe aortic insufficiency and dilatation of the left ventricle (end-diastolic diameter 80 mm). In addition, floating structures were found on echocardiography that were consistent with vegetations on the mitral annuloplasty ring (Fig. 1). Diagnostic work-up for possible endocarditis was performed. At the time of presentation, the patient was afebrile, there was mild elevation of leukocytes and a C-reactive protein (CRP) of 25 mg/L (normal value: < 5 mg/L). Blood cultures were drawn, and empiric antimicrobial treatment with intravenous ampicillin/sulbactam was initiated. Assuming a device-related endocarditis, the patient underwent repetition of surgery. After dissection of adhesions and connection to cardiopulmonary bypass, the heart was explored. The aortic valve showed signs of cusp retraction and low commissural height, there was no evidence of active endocarditis. Repair was considered not feasible, and the valve replaced with a 25 mm mechanical prosthesis (St. Jude Medical). The mitral valve was inspected; the valve itself was found intact, but there were gross vegetations located on the annuloplasty ring. The ring was excised; no new annular stabilization was performed. The postoperative course was unremarkable.

After surgery, vancomycin was added to the empiric antimicrobial regimen to cover pathogens giving rise to prosthetic device infections, in particular coagulase-negative staphylococci. Microbiologic cultures of the surgically removed annuloplasty ring grew *P. stutzeri*. This was confirmed by polymerase chain reaction (PCR) assays, and no additional pathogens were identified.

Thus, the diagnosis of definite infective endocarditis was made [2]. The antimicrobial treatment was immediately adjusted to an antipseudomonal regimen consisting of piperacillin/tazobactam and gentamicin. The isolated *P. stutzeri* strain was found susceptible to several antimicrobials including piperacillin/tazobactam, ceftazidime, and the carbapenems. Minimal inhibitory concentrations (MICs) were lower for ceftazidime than for piperacillin/tazobactam, and treatment was thus re-adjusted to ceftazidime intravenously for four weeks. Gentamicin

* Corresponding author.

E-mail address: soeren.becker@uks.eu (S.L. Becker).

http://dx.doi.org/10.1016/j.idcr.2017.07.010

Received 4 July 2017; Received in revised form 27 July 2017; Accepted 27 July 2017

2214-2509/ © 2017 The Authors. Published by Elsevier Ltd. This is an open access article under the CC BY-NC-ND license (http://creativecommons.org/licenses/BY-NC-ND/4.0/).







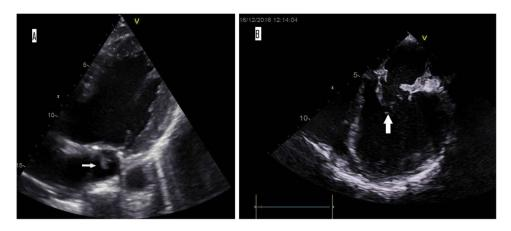

Fig. 1. (A) Transthoracic echocardiography of a patient with *P. stutzeri* endocarditis, apical view of the left heart demonstrating a floating structure on the mitral ring, which is suggestive of a bacterial vegetation (arrow). (B) Transesophageal echocardiography of the same patient: long section of the mitral valve, demonstrating the same floating structure (arrow).

Table 1

Overview about the published cases of human *P. stutzeri* infections in the international literature (1995–2017), providing clinical information on the site of infection and the country where the infection occurred. Note: Cases published until 1994 have previously been summarised in another review [9].

Clinical description of <i>P. stutzeri</i> infection	No. of reported cases	Year of publication	Country	Reference
Bacteremia in a patient with acute leukemia	1	1995	Spain	[16]
Meningitis in a patient with HIV infection	1	1996	Spain	[17]
Pleural empyema in a cirrhotic patient	1	1996	Spain	[18]
Bacteremia related to a bullous skin eruption	1	1996	Australia	[19]
Community-acquired pneumonia with empyema	1	1997	Spain	[20]
Endophthalmitis after cataract surgery	1	1998	Czech Republic	[21]
Community-acquired vertebral osteomyelitis	1	1999	USA	[22]
Prosthetic joint infection of the knee in a patient with acute promyelocytic leukemia	1	2000	Israel	[23]
Panophthalmitis with orbital abscess	1	2001	USA	[24]
Endocarditis caused by P. stutzeri and Streptococcus salivarius	1	2002	Spain	[13]
Bacteremia in a patient with ecthyma gangraenosum and systemic vasculitis	1	2004	France	[25]
Community-acquired pneumonia with empyema in a young boy	1	2004	Turkey	[26]
Bacteremia	4	2004	Taiwan	[27]
Endophthalmitis after cataract surgery	1	2006	India	[28]
Pneumonia in an HIV patient	1	2006	United Kingdom	[10]
Posttraumatic osteitis of the left femur	1	2006	Morocco	[29]
Brain abscess in a child after previous neurosurgery	1	2006	USA	[30]
Neonatal sepsis in a baby born to a mother with pre-eclampsia and prematurely ruptured membranes	1	2007	Saudi Arabia	[31]
Posttraumatic knee infection in a child	1	2007	Israel	[32]
Bacteremia cases in a teaching hospital over a 1-year period, all except one in patients with chronic diseases (COPD, renal insufficiency)	8	2007	Brazil	[15]
Conjunctivitis after cataract surgery	1	2008	India	[33]
Relapse of P. stutzeri endocarditis four years after initial presentation	1	2009	France	[14]
Fatal community-acquired meningitis in an immunocompetent 73-year old patient	1	2009	Turkey	[34]
Two cases of ventilator-associated pneumonia and one case of diabetic ulcer infection	3	2009	Italy	[35]
Peritonitis	1	2010	Turkey	[36]
28 patients with detection of <i>P. stutzeri</i> from a sterile site ($n = 18$, blood; $n = 4$, peritoneal fluid; $n = 3$, conjunctiva; $n = 2$, synovial fluid; $n = 1$, cerebrospinal fluid)	28	2012	Israel	[37]
Peritonitis in a 82-year old patient on continuous ambulatory peritoneal dialysis (CAPD)	1	2013	South Korea	[38]
Necrotizing pneumonia in a patient with concomitant pulmonary tuberculosis	1	2014	Taiwan	[11]
Corneal ulcer in a 25-year old patient after previous neurosurgery	1	2015	India	[39]
Bacteremia with carbapenem-resistant <i>P. stutzeri</i> in a patient undergoing hematopoietic stem cell transplantation	1	2015	China	[40]
Meningitis during vedolizumab treatment in a patient with Crohn's disease	1	2015	USA	[41]
Prosthetic vascular graft infection and prosthetic osteomyelitis of the tibia	2	2016	Canada	[42]
Prosthetic valve endocarditis (present case)	1	2017	Lebanon	-

was stopped after 7 days.

Follow-up echocardiographic studies were unremarkable. All blood cultures taken during the further in-hospital stay of the patient remained negative. The patient was discharged home in good general condition on oral ciprofloxacin for additional four weeks. Upon several follow-up outpatient visits after completion of the antimicrobial treatment, the patient was asymptomatic and no irregularities were seen on echocardiography.

Discussion

The case reported here is the fourth description of an endocarditis

due to the gram-negative bacterium *P. stutzeri*, and the first one in a patient with Marfan syndrome. Gram-negative pathogens account for less than 10% of all cases of infective endocarditis worldwide [3,4], and endocarditis due to *Pseudomonas* spp. is a rarity. However, previous reports indicated that unusual bacterial pathogens such as *Abiotrophia defectiva* [5], *Brucella suis* [6] and *Neisseria mucosa* [7] might be of particular relevance as agents of infective endocarditis in patients with Marfan syndrome.

P. stutzeri was first described by Burri and Stutzer in 1895 [8]. This gram-negative, rod-shaped, aerobic, and oxidase-positive bacterium is naturally found in soil and water [1]. When a clinical specimen grows the organism, it is commonly considered as colonization or

contamination [9]. True human infections with this bacterium occur particularly in immunocompromised patients with chronic comorbidities or a history of previous surgery, and are frequently related to prosthetic devices. Indeed, it has also been hypothesized that *P. stutzeri* infections may develop more easily in inflamed tissue, as it was observed in two patients being treated for pulmonary tuberculosis with considerable parenchymal destruction, who developed complicating superinfections with *P. stutzeri* [10,11].

A review published in 1994 concluded that P. stutzeri rarely causes clinical disease and generally responds well to targeted antimicrobial treatment [9]. Based on the detection of this pathogen in our case, we performed a literature review of all clinical cases of infections due to P. stutzeri being published in MEDLINE-indexed journals between 1 January 1995 and 31 May 2017. The major findings are summarized in Table 1. We noted a considerable increase in cases of P. stutzeri infections. Whereas only 20 patients had been reported in the literature until 1994, our case represents the 73rd description of an infection due to this pathogen in the 23-year period ever since. The most common types of infection were bacteremia (n = 35, 48%), ocular infections (n = 8, 11%), pneumonia and pleural empyema (n = 7, 10%) as well as bone and joint infections (n = 7, 10%). Peritonitis and infections of the central nervous system were also detected. However, only three cases of P. stutzeri endocarditis have been reported previously [12-14], two of which were related to prosthetic valves and occurred up to 4 years after cardiac surgery. In our case, the source of the patient's P. stutzeri infection could not be unambiguously identified, but there might have been a relation to the patient's previous surgery in Lebanon.

We found a striking geographical distribution of P. stutzeri infections, with 62% of all globally reported cases being detected in the Mediterranean Basin, most frequently in Israel (n = 30), Spain (n = 5), Italy (n = 3) and Turkey (n = 3). Of note, very few cases were reported from the United States of America and Western Europe. One series from Brazil reported eight cases of bacteremia in a single hospital, which might have been related to a common source of contamination [15]. The three previous cases of endocarditis had been reported from France, Israel and Spain, all of which are countries in the Mediterranean Basin. Our patient was from Lebanon, which further underscores the potential geographical pattern of P. stutzeri infection. It remains unclear whether these observations relate to higher rates of contaminated medical equipment and devices in this region or whether there are specific biological factors favouring the growth of P. stutzeri in such environments. Further investigations are warranted to elucidate these associations.

We conclude that *P. stutzeri*, even though frequently considered as contaminant, can give rise to potentially severe infections, including endocarditis. A literature review suggests that *P. stutzeri* might occur more frequently in Israel and other countries of the Mediterranean Basin.

Conflicts of interest

All authors report no conflict of interest relevant to this article.

Funding

This research did not receive any specific grant from funding agencies in the public, commercial, or not-for-profit sectors.

References

- Lalucat J, Bennasar A, Bosch R, Garcia-Valdes E, Palleroni NJ. Biology of Pseudomonas stutzeri. Microbiol Mol Biol Rev 2006;70:510–47.
- [2] Li JS, Sexton DJ, Mick N, Nettles R, Fowler Jr. VG, et al. Proposed modifications to the Duke criteria for the diagnosis of infective endocarditis. Clin Infect Dis 2000;30:633–8.
- [3] Ambrosioni J, Hernandez-Meneses M, Tellez A, Pericas J, Falces C, et al. The changing epidemiology of infective endocarditis in the twenty-first century. Curr

IDCases 10 (2017) 22-25

Infect Dis Rep 2017;19:21.

- [4] Vogkou CT, Vlachogiannis NI, Palaiodimos L, Kousoulis AA. The causative agents in infective endocarditis: a systematic review comprising 33,214 cases. Eur J Clin Microbiol Infect Dis 2016;35:1227–45.
- [5] Lainscak M, Lejko-Zupanc T, Strumbelj I, Gasparac I, Mueller-Premru M, et al. Infective endocarditis due to Abiotrophia defectiva: a report of two cases. J Heart Valve Dis 2005;14:33–6.
- [6] Carrington M, Choe U, Ubillos S, Stanek D, Campbell M, et al. Fatal case of brucellosis misdiagnosed in early stages of *Brucella suis* infection in a 46-year-old patient with Marfan syndrome. J Clin Microbiol 2012;50:2173–5.
- [7] Dowling JN, Lee WS, Sacco RJ, Ho M. Endocarditis caused by Neisseria mucosa in Marfan's syndrome. Ann Intern Med 1974;81:641–3.
- [8] Burri R, Stutzer A. Über Nitrat zerstörende Bakterien und den durch dieselben bedingten Stickstoffverlust. Zentbl Bakteriol Parasitenkd 1895;1:257–65. in German.
 [9] Noble RC, Overman SB. Pseudomonas stutzeri infection: a review of hospital isolates
- and a review of the literature. Diagn Microbiol Infect Dis 1994;19:51–6. [10] Loyse A, Storring RA, Melzer M. *Pseudomonas stutzeri* pneumonia in an HIV ser-
- opositive patient. J Infect 2006;53:75–6. [11] Lin KH, Chen CM, Wang JH, Ho MW. *Pseudomonas stutzeri* necrotizing pneumonia in
- pre-existing pulmonary tuberculosis. Intern Med 2014;53:2543–6.
 [12] Rosenberg I, Leibovici L, Mor F, Block C, Wysenbeek AJ. *Pseudomonas stutzeri*
- [12] Iosenberg J, Jerborketic Valve endocarditis. J R Soc Med 1987;80:457–9.
 [13] Lopez A, Baraia-Etxaburu J, Ezpeleta C, Teira R, Ayarza R, et al. Multimicrobial
- [13] Lopez A, Barata-Etxaburti J, Ezpereta C, Teira K, Ayarza K, et al. Multimicrobial endocarditis caused by *Streptococcus salivarius and Pseudomonas stutzeri*: good course after early surgery. An Med Interna 2002;19:53–4. in Spanish.
- [14] Grimaldi D, Podglajen I, Aubert A, Buu-Hoi A, Diebold B, et al. Case of indolent endocarditis due to *Pseudomonas stutzeri* with genetic evidence of relapse after 4 years. J Clin Microbiol 2009;47:503–4.
- [15] Leão LS, Passos XS, Reis C, Valadão LM, Silva Mdo R, et al. Phenotyping of bacteria isolated in blood cultures from critical patients. Rev Soc Bras Med Trop 2007. in Portuguese.
- [16] Vela D, Ribera JM, Lopez MP, Gimenez M. Sepsis due to Pseudomonas stutzeri in a patient with acute leukemia. Med Clin (Barc) 1995. in Spanish.
- [17] Roig P, Orti A, Navarro V. Meningitis due to *Pseudomonas stutzeri* in a patient infected with human immunodeficiency virus. Clin Infect Dis 1996;22:587–8.
- [18] Xiol X, Castellvi JM, Guardiola J, Sese E, Castellote J, et al. Spontaneous bacterial empyema in cirrhotic patients: a prospective study. Hepatology 1996;23:719–23.
- [19] Priestley GS, Holland J, Marsh B, Wilson R. Pseudomonas stutzeri septicaemia in association with a bullous skin eruption. Anaesth Intensive Care 1996;24:710–3.
- [20] Campos-Herrero MI, Bordes A, Rodriguez H, Perera A, Gonzalez B, et al. *Pseudomonas stutzeri* community-acquired pneumonia associated with empyema: case report and review. Clin Infect Dis 1997;25:325–6.
- [21] Jirásková N, Rozsíval P. Delayed-onset *Pseudomonas stutzeri* endophthalmitis after uncomplicated cataract surgery. J Cataract Refract Surg 1998;24:866–7.
- [22] Reisler RB, Blumberg H. Community-acquired *Pseudomonas stutzeri* vertebral osteomyelitis in a previously healthy patient: case report and review. Clin Infect Dis 1999;29:667–9.
- [23] Bishara J, Robenshtok E, Samra Z, Pitlik S. Prosthetic knee septic arthritis due to *Pseudomonas stutzeri*. Can J Infect Dis 2000;11:329–31.
- [24] Lebowitz D, Gurses-Ozden R, Rothman RF, Liebmann JM, Tello C, et al. Late-onset bleb-related panophthalmitis with orbital abscess caused by *Pseudomonas stutzeri*. Arch Ophthalmol 2001;119:1723–5.
- [25] Puzenat E, Chirouze C, Khayat N, Aubin F, Estavoyer JM, et al. Ecthyma gangrenosum caused by *Pseudomonas stutzeri* with bacteraemia and systemic vascularitis. Rev Med Interne 2004;25:315–8. in French.
- [26] Kose M, Ozturk M, Kuyucu T, Gunes T, Akcakus M, et al. Community-acquired pneumonia and empyema caused by *Pseudomonas stutzeri*: a case report. Turk J Pediatr 2004;46:177–8.
- [27] Lee NY, Yan JJ, Lee HC, Liu KH, Huang ST, et al. Clinical experiences of bacteremia caused by metallo-beta-lactamase-producing gram-negative organisms. J Microbiol Immunol Infect 2004;37:343–9.
- [28] Malathi J, Madhavan HN, Therese KL, Margarita S. Phacoemulsification probe as a source of postoperative endophthalmitis following phacoemulsification cataract extraction (PKE) surgery – DNA sequencing-based study. J Hosp Infect 2006;62:117–9.
- [29] Elouennass M, Frikh M, Raissouni Z, Bajjou T, Ouaaline M. Pseudomonas stutzeri osteitis: A case study. Med Mal Infect 2006. in French.
- [30] Yee-Guardino S, Danziger-Isakov L, Knouse M, Bingaman W, Sabella C, et al. Nosocomially acquired *Pseudomonas stutzeri* brain abscess in a child: case report and review. Infect Control Hosp Epidemiol 2006;27:630–2.
- [31] Bello CS. Pseudomonas stutzeri: a rare cause of neonatal septicaemia. East Mediterr Health J 2007;13:731–4.
- [32] Miron D, Keness Y, Bor N, Spiegel R, Horowitz Y. *Pseudomonas stutzeri* knee arthritis in a child: case report and review. J Pediatr Orthop B 2007;16:419–21.
- [33] Malhotra S, Singh K. Pseudomonas stutzeri associated conjunctivitis. Indian J Pathol Microbiol 2008;51:572.
- [34] Sunbul M, Zivalioglu M, Tasdelen Fisgin N. Community-acquired *Pseudomonas stutzeri* meningitis in an immunocompetent patient. Mikrobiyol Bul 2009. in Turkish.
- [35] Nicolosi D, Nicolosi VM, Cappellani A, Nicoletti G, Blandino G. Antibiotic susceptibility profiles of uncommon bacterial species causing severe infections in Italy. J Chemother 2009;21:253–60.
- [36] Ceri M, Ortabozkoyun L, Altay M, Unverdi S, Kurultak I, et al. Peritonitis due to *Pseudomonas stutzeri*, an organism that may be difficult to culture. Perit Dial Int 2010;30:484–6.
- [37] Bisharat N, Gorlachev T, Keness Y. 10-years hospital experience in Pseudomonas

A. Shalabi et al.

stutzeri and literature review. Open Infect Dis 2012;6:21-4.

- [38] Park SW, Back JH, Lee SW, Song JH, Shin CH, et al. Successful antibiotic treatment of *Pseudomonas stutzeri*-induced peritonitis without peritoneal dialysis catheter removal in continuous ambulatory peritoneal dialysis. Kidney Res Clin Pract 2013;32:81–3.
- [39] Kalra D, Sati A, Shankar S, Jha A. Corneal infection by *Pseudomonas stutzeri* following excision of trigeminal nerve schwannoma. BMJ Case Rep 2015;2015.
- [40] Wang L, Wang Y, Fan X, Tang W, Hu J. Prevalence of resistant gram-negative bacilli

in bloodstream infection in febrile neutropenia patients undergoing hematopoietic stem cell transplantation: a single center retrospective cohort study. Medicine (Baltimore) 2015;94:e1931.

- [41] Boland BS, Dulai PS, Chang M, Sandborn WJ, Levesque BG. Pseudomonas meningitis during vedolizumab therapy for Crohn's disease. Am J Gastroenterol 2015;110:1631–2.
- [42] Bonares MJ, Vaisman A, Sharkawy A. Prosthetic vascular graft infection and prosthetic joint infection caused by *Pseudomonas stutzeri*. IDCases 2016;6:106–8.